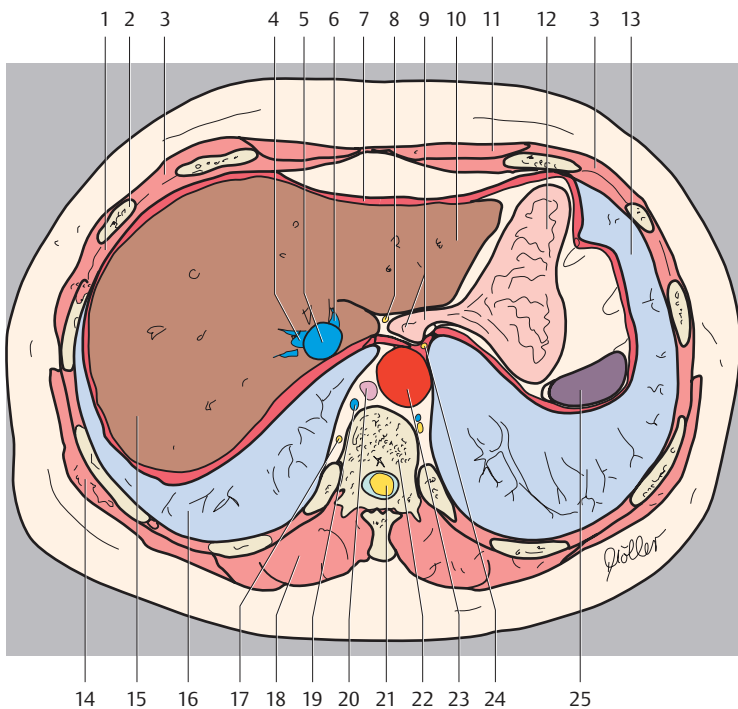




- | | |
|-----------------------------|-------------------------------------|
| 1. Intercostal muscle | 17. Sympathetic trunk |
| 2. Rib | 18. Erector spinae muscle |
| 3. External oblique muscle | 19. Azygos vein |
| 4. Right hepatic vein | 20. Thoracic duct |
| 5. Inferior vena cava | 21. Spinal cord |
| 6. Left hepatic vein | 22. Thoracic vertebra |
| 7. Diaphragm | 23. Descending aorta |
| 8. Vagus nerve | 24. Posterior vagal trunk |
| 9. Esophagus | 25. Spleen |
| 10. Liver (left lobe) | 26. Intercostal lymph nodes |
| 11. Rectus abdominis muscle | 27. Prevertebral lymph nodes |
| 12. Stomach | 28. Para-aortal lymph nodes |
| 13. Left lung | 29. Superior phrenic lymph nodes |
| 14. Latissimus dorsi muscle | 30. Inferior phrenic lymph nodes |
| 15. Liver (right lobe) | 31. Right gastric lymph nodes |
| 16. Right lung | 32. Left gastroepiploic lymph nodes |