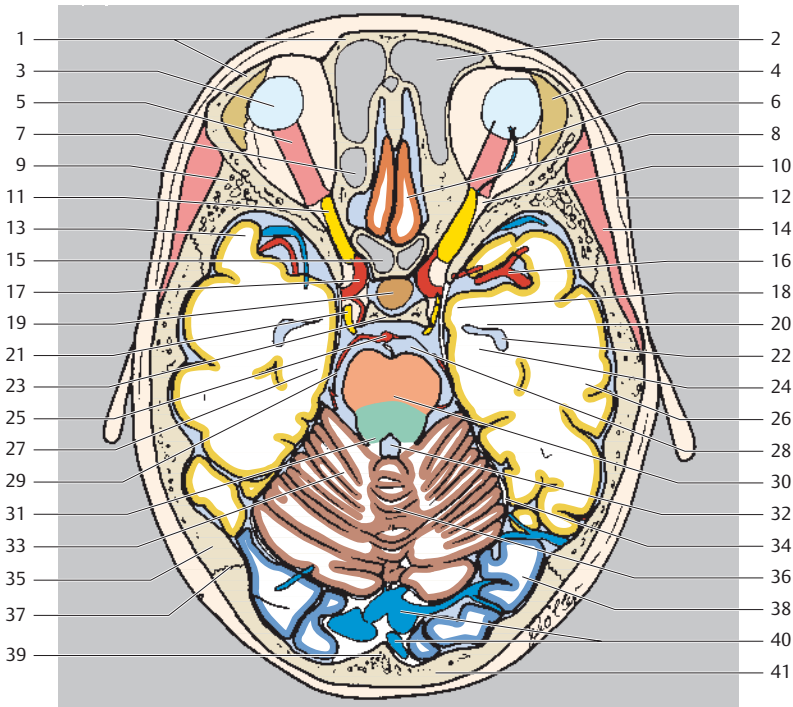




- | | |
|-----------------------------------|--------------------------------------|
| 1 Frontal bone | 21 Abducent nerve |
| 2 Frontal sinus | 22 Lateral ventricle (temporal horn) |
| 3 Eyeball | 23 Dorsum sellae |
| 4 Lacrimal gland | 24 Hippocampus |
| 5 Superior rectus muscle | 25 Basilar artery |
| 6 Ophthalmic vein | 26 Middle temporal gyrus |
| 7 Ethmoidal cells | 27 Parahippocampal gyrus |
| 8 Straight gyrus | 28 Prepontine cistern |
| 9 Sphenoidal bone | 29 Posterior cerebral artery |
| 10 Superior orbital fissure | 30 Pons |
| 11 Optic nerve | 31 Superior cerebellar peduncle |
| 12 Temporoparietal muscle | 32 Fourth ventricle |
| 13 Superior temporal gyrus | 33 Anterior lobe of cerebellum |
| 14 Temporal muscle | 34 Tentorium cerebelli |
| 15 Sphenoidal sinus | 35 Temporal bone |
| 16 Middle cerebral artery | 36 Vermis of cerebellum |
| 17 Internal carotid artery | 37 Lambdoid suture |
| 18 Uncus of parahippocampal gyrus | 38 Occipital gyri |
| 19 Pituitary gland | 39 Internal occipital protuberance |
| 20 Amygdaloid body | 40 Confluence of sinuses |
| | 41 Occipital bone |